Heart and blood vessels: Anatomical overview for diagnostics, radiology, and surgery with applications for detecting cancers and aneurysms

Heena Baria¹, Megha Jagga², Vijaysinh R. Patil³, Shashikant Deepak⁴, Yuvraj Parmar⁵, Roopashree Rangaswamy⁶

¹ Parul Institute of Nursing, Parul University, Vadodara, Gujarat, India

- ² Centre of Research Impact and Outcome, Chitkara University, Rajpura, Punjab, India
- ³ Department of Cardiology, Krishna Institute of Medical, Maharashtra, India
- ⁴ Department of UGDX, ATLAS SkillTech University, Mumbai, Maharashtra, India
- ⁵ Chitkara Centre for Research and Development, Chitkara University, Himachal Pradesh, India
- ⁶ Department of Chemistry, School of Sciences, Jain (Deemed to be University), Bangalore, India

Objective: Study's proposal was to analyze the heart's anatomy and blood arteries for use in radiography, surgery, and diagnostics.

Material and Methods: The 18,686 individuals who underwent Coronary Angiography (CAG), 6 were found to have Arteria Lusoria (AL). In these scenarios, the subclavian arteries, which traverse superiorly and laterally towards the right side with the posterior mediastinum, originate as branches of the aortic arch. These include the Right Subclavian Artery (RSA), Left Subclavian Artery (LSA), Right and Left Common Carotid Artery (RCA and LCCA), and Aberrant Right Subclavian Artery (ARSA). The complicated remodeling of the pair of branchial arches is often caused by a tear in the right ventral aorta near the sixth cervical intersegmental artery.

Result: Right radial access was tried in 4 scenarios, in three of which AL was diagnosed. One patient underwent a successful right transradial percutaneous coronary surgery, and all were successful. Coronary Angiography (CAG) and Percutaneous Coronary Intervention (PCI) are safe and effective procedures for patients with AL when the right radical access is used. Chest X-ray and esophagography results are used together to determine the presence or absence of an arch abnormality. Often, it shows no symptoms. It results in Dysphagia lusoria, dyspnea, and persistent coughing when symptoms are present. Dysphagia lusoria treatment is recommended to relieve its symptoms and stop aneurysmal dilatation-related consequences.

Conclusion: It is important to distinguish between an AL and other disorders that present with weight loss, coughing, dysphagia, dyspnea, and pericardial pain. This might be also useful in oncology studies to understand which primary tumors metastasize to the heart and the most common routes of spread.

Keywords: anatomical analysis, heart and blood vessels, Arteria Lusoria (AL), Coronary Angiography (CAG), Percutaneous Coronary Intervention (PCI), oncology, tumors, metastatic spread

Address for correspondence:

Heena Baria

Parul Institute of Nursing, Parul University, Vadodara, Gujarat, India

E-mail: heena.baria59247@paruluniversity.ac.in

Word count: 3892 Tables: 02 Figures: 03 References: 17

 Received:
 14 August, 2024, Manuscript No. OAR-24-147158

 Editor Assigned:
 17 August, 2024, Pre-QC No. OAR-24-147158(PQ)

 Reviewed:
 01 September, 2024, QC No. OAR-24-147158(Q)

 Revised:
 08 September, 2024, Manuscript No. OAR-24-147158(R)

 Published:
 16 September, 2024, Invoice No. J-147158

INTRODUCTION

As a component of the cardiovascular system, the heart and veins work in tandem to pump blood throughout the body. The heart, a muscle organ crucial to life, is situated in the chest between the lungs. Action is carried out by the heart, an organ that pumps blood through the circulatory system [1]. As part of the intricate remodeling of the two branchial arches, it usually arises from an injury in the right dorsal aorta near the sixth cervical intersegmental artery [2]. Vases, capillaries, and arteries comprise the cardiovascular system. While oxygenated blood is carried throughout the body via the arteries, low-oxygen blood returns to the heart through the veins. Capillaries are tiny, thin-walled channels that connect arteries and veins are used by both blood and tissues to exchange contaminants, nutrients, and oxygen [3]. Electrocardiograms (ECGs), a couple of the cardiovascular system's diagnostic techniques are cardiac catheterization. Because ECGs capture the heart's electrical activity, they are used to identify irregular heartbeats and other cardiac problems. Echocardiograms are devices that employ sound waves to create pictures of the heart, which are useful for evaluating heart health and identifying abnormalities. A small tube is inserted into an arm or leg blood vessel and threaded up to the heart during cardiac catheterization. Dye is then injected to highlight the blood vessels and any blockages or abnormalities [4]. A number of radiographic procedures, including Computed Tomography (CT), Magnetic Resonance Imaging (MRI), and X-rays, are available to diagnose cardiovascular issues. The size and form of the heart can be seen on X-rays, but the heart and surrounding tissues may be seen in more detail on CT and MRI scans [5]. The cardiovascular system can be operated on by angiography, stenting, bypass surgery, and valve replacement. A catheter with a balloon on the end is used in angioplasty to open a blocked or constricted artery. A tiny mesh tube is inserted into the artery during stenting to assist maintain it open. During bypass surgery, blood is redirected around a blocked artery via a blood vessel in another area of the body. When a heart valve has to be substituted, the damaged valve is taken out and an artificial valve is inserted [6].

Morphological features associated with markers of myocardial damage (ischemia), such as sudden cardiac events (arrest or death), were searched for in individuals having an abnormal aortic origin of a coronary artery [7]. Treatment and diagnosis can be challenging due to the wide variety of lesions that can affect the heart, including both benign and malignant conditions.

A description of cardiac malignancies, including epidemiology, auricle (L. auris-ear), named for the likeness it bears to a dog's ear. imaging, histology, diagnostic workup, therapy, and prognoses, The auricle widens the opening to the atrium. The right atrium is was attempted using a heart chamber prevalence method [8]. supplied by the inferior, better, and coronary sinuses. Several case studies from 18-months experience were included in the investigation, which concentrated on recent developments in DSCT therapy employing DE technology in pediatric patients The ventricles' walls, both the left and right, are robust. There is a with congenital heart disease [9]. Updating existing understanding discernible difference in the porosity of the right and left ventricle of embryology, fascicular microanatomy, circulation, stress walls. The left ventricle is notably smaller and more depressed than site anatomy, and median nerve ultrasonographic architecture the right ventricle. There is about a threefold increase in the wall [10]. Its anatomy and its clinical, surgical, or diagnostic uses are thickness among the two ventricles of the left ventricle. discussed below. The effects of several therapies for Arteriovenous Malformations (AVMs) of the extracranial head and neck were investigated [11]. Sentinel Lymph Node (SLN) biopsy's fundamental ideas and clinical elements were provided. The SLN is the first node to leave a tumor directly [12]. Important cancer treatments that lessen the side effects of a large nodal dissection include locating and pathologically examining the SLN. The majority of the time, the development and broad application of precise non-invasive imaging techniques like CT and MR angiography are associated with this arch aberration. For the clinician caring for a patient with this problem, the research provides an easy-to-understand anatomical overview of heart and blood vascular tests, imaging, and surgery.

MATERIALS AND METHODS

The heart is an organ with muscles that increases the heart rate into the blood arteries of the circulatory system in most mammals. Blood helps the body remove metabolic wastes and carries nutrients and oxygen throughout it. The senatorial node contains a group of peacemaking cells that control the heart's rhythmic Arteries beating.

Patient's data

The proceeded by utilizing the Atrial Lymphoma (AL) through the electronic medical records of hospitalized patients. By meticulously identifying all recorded instances of AL that necessitated Coronary Angiography (CAG), we then crossreferenced these cases to verify which of these procedures involved the use of trans-radial access.

Anatomy structure of heart and blood vessels

The mediastinum, or middle of the chest, is where the human heart is located, situated between the fifth and eighth ribs. The heart's outer line of protection is the pericardium, a doublemembrane sac that joins the heart to the mediastinum. The heart is protected from the front by the sternum and ribs and from the back by the vertebral column. At the top of the heart is where the pulmonary trunk, superior vena cava, and aorta merge. The 3rd layer of costal cartilage is roughly equivalent to the apex of the heart.

Heart

2 higher atria act as intake valves, while 2 lower ventricles act as outlet valves in a 4-chambered heart.

Atria

The atria, both left and right, have very thin walls. The right atrium the several ARSA structures. is larger than its left counterpart. The form of the right atrium is close to that of a square. Each atrium has a structure called an

Ventricles

Valves

- The valve that separates the right atrium and ventricle is called the tricuspid valve. It is referred to as the right atrioventricular valve occasionally.
- The atrium, which houses the heart's upper chambers, and the ventricle, which houses the heart's lower chambers, is joined by the left atrioventricular (bicuspid) valve.
- The arterial semi-lunar valve is located at the intersection of the pulmonary artery and the right ventricle.
- When the aorta leaves the left ventricle, it does so through a semilunar valve.

Blood vessels

The components of the circulatory system responsible for transporting blood across the body are called blood vessels. The blood vessel is their artery, capillaries, vein, etc.

The aortic semilunar valve allows blood to exit the left ventricular and go throughout the body. The initial part of the cardiovascular system and the main artery in the body is the aorta. The aorta gets branches that carry blood to the upper body and enters the abdominal cavity through the aortic arch that forms as it passes through the diaphragmatic aortic hole at the junction of the thoracic ten vertebrae.

Veins

Venules are the precursor capillaries that mature into veins. The inferior vena cava empties the heart and lower body, while the superior empties the upper body. They form the venous system. The right atrium receives blood from these 2 big veins.

Anatomy of AL

The left aortic arch is the sequential origin of the ARSA, LSA, RSA, and RCCA, which define the AL configuration. After exiting the thoracic cavity by the left aortic arch or proximal descending aorta, one must move up and to the right, behind the stomach or in the area between the 2 and the trachea. Infundibulum's can form in up to 60% of cases at the location of the thoracic subclavian artery origin. Ever since the initial clinical diagnosis of AL, the ailment has been referred to as "Kommerell's diverticulum" since Burckhard F. Kommerell used the phrase "aortic diverticulum" to characterize it. Some have proposed that it is a segment of the dorsal aorta on the right side. Figure 1 depicts the construction of

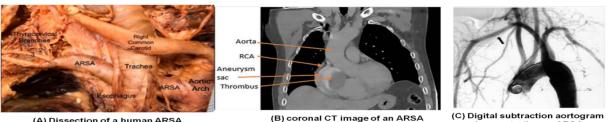

(A) Dissection of a human ARSA

Fig. 1. Anatomy of the different structures of ARSA

(C) Digital subtraction aortogram demonstrating an ARSA

Diagnosis and radiology

Chest X-rays and esophagography findings are the backbones of diagnosing and separating arch abnormalities. The aberrant artery shows up on lateral chest radiographs as a circular, localized density that extends from the aortic arch's upper border. Even in individuals with regularly originating right subclavian arteries, on the anterior-posterior projecting, the density of the mediastinum rises at an angle from the aortic arch's top edge. To describe AL, are still commonly used to assess the condition. In a right anterior oblique view, the esophagus curves upward, past the aortic arch. When viewed from the left anterior oblique, the front, and the side, AL makes a wedge-shaped impression in the esophagus's dorsal region. When the ARSA is in its forward position, the esophagus left anterior wall will be depressed. Echocardiography, computed tomography, and Magnetic Resonance (MR) angiography are all capable of displaying the vascular architecture and its connection to surrounding tissues, but there have been few studies comparing their sensitivity and specificity. This abnormality can occasionally occur during traditional angiography and vascular therapies, requiring either prompt correction of the anomaly or rerouting of additional procedures due to anatomy (Figure 1).

Surgery

Tab. 1. D with AL pa

Most people with ARSA are asymptomatic and do not require treatment. Young children are frequently affected by dysphagia lusoria; therapy is advised to alleviate symptoms; however, symptoms cannot always go away after treatment. Aneurysmal dilata- RESULTS AND DISCUSSION tion of the lusorian artery strength cause serious consequences, thus it's important to have treatment to avoid those problems. All but one of the recorded instances of aneurysmal ARSA that were treated conservatively ended in death. This is because the aneurysm eventually ruptured or fistulized. This calls for a proactive approach to management. This relieved pressure on the esophagus and let patients with dysphagia swallow more easily. Despite promising early results, right arm ischemia can develop if the blood supply is divided without being restored. Although subclavian steel can be used to manage the condition, the aberrant artery

should be anastomosed to the Right Coronary Artery (RCA) to restore blood flow. In scenario of symptomatic, non-aneurysmal ARSA, an extra thoracic, right supraclavicular incision is used. Patients with Kommerell's diverticulum, significant aortic disease or aneurysm, or signs of an accompanying dissection can require aortic side-or cross-clamping. Those who require it should have access to cardiopulmonary bypass. Mild to severe hypothermia, or cardiac arrest caused by deep hypothermia, can call for a partial cardiopulmonary bypass aortic arch replacement due to aortic arch disease.

Endovascular treatment of Abdominal Aortic Aneurysms (AAAs) in individuals who are not suitable surgical candidates, utilizing 2 approaches: The use of a Polytetrafluoroethylene (PTFE) coated stent-graft to block off the aneurysm and repair the bent aberrant artery; bypassing the aberrant subclavian artery's genesis from the carotid to the subclavian arteries; occluding the proximal lusorian artery at its connection to the aorta with an aortic endoprosthesis. The landing region" for the endoprosthesis, which is the distance between the ARSA origins and the left subclavian artery, must be at least 10 mm long when an aortic stent graft is used. There is proof that with a percutaneous exclusion, Anterior Communicating Artery (ACA) aneurysms can eventually reduce to between 4% and 50% of their original size. To determine the effectiveness and safety of endovascular exclusion of aneurysmal ARSA for symptom alleviation, more study is required.

The 2 AL patients who underwent CAG with femoral access had any prior attempts at radial access. In one of these 2 scenarios, AL was discovered following cardiac catheterization, therefore, we knew for sure that the patient in issue had not opted for an arterial approach to sidestep the AL. Only 4 patients with AL were identified among the 13,243 trans-radial CAG instances when Right Radial (RR) and Left Radial (LR) access was tried, and all were successful. Table 1 depicts the descriptive Right Radial Access (RRA) with AL patients.

Descriptive the RRA patients	Sce- nario	Ac- cess	Numeral of Differ- ence set	Catheterization of the Ascend- ing aorta	Period of the Whole Process(mins)	Period of the Whole Procedure(mins)	Aor- togra- phy	PCI on de- mand	Pro- tocol CAG
		RR	81	JL 3.5	13	40	✓	-	~
	1	RR	361	JL 4	39	115	-	✓	✓
		LR	101	JCL 3.5	17	37	-	-	✓
	2	RR	N/A	Tiger	20	48	-	-	✓
	3	RR	231	JL 3.5	33	91	-	✓	✓
	4	RR	201	Amplatz Left 2	17	44	✓	-	√

Due to challenges with radial access for Coronary Angiography The measurement of surface area is shown in figure 2. The ARSA's analysis of AL and the subsequent.

(CAG), 2 patients (Individuals 1 and 2) had their Aortic Lesions bottom grew larger at the aortic arch's anterior surface before be-(AL) diagnosed through aortography. In Scenario 3, CT chest coming smaller as it moved into the esophagus. Along the way scans conducted before the CAG procedure identified AL; how- to the upper right extremities, it continued to be bigger than the ever, the patient's medical history does not suggest that the opera- right subclavian artery. Neither ARSA variant showed any distive was conscious of this analysis during the CAG. In scenario 4, a cernible distal branching pattern abnormalities or a Kommerell's thoracic aortic aneurysm detected via CT chest imaging led to the Diverticulum (KOD). The common RCCA and the bases of the RSA and LSA were of similar size.

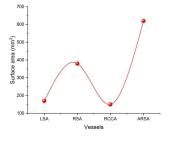

Fig. 2. Surface area measurement of AL

Figure 3 depicts the Cardiac anomaly with AL. In a database of drome. Constantly present with AL is a nonrecurring inferior 15,871 echocardiograms, a retrospective analysis revealed that right laryngeal nerve, which represents a trap in cervical surgery 68% of those with AL had cardiac anomalies, most commonly because it will not take its regular course and is therefore vulnerseptal defects, left ventricular obstructive lesions, and conotrun- able to injury. Table 2 depicts the prevalence of cardiac anomaly cal abnormalities. ARSA has been connected to an aberrant right with AL. thoracic duct, which in turn has been associated with Down syn-

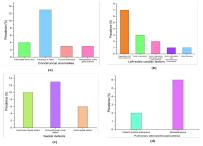

Fig. 3. Cardiac anomaly with AL

Tab. 2. Prevalence of cardiac anom-	Cardiac Anomaly	Prevalence (%)	
aly with AL	Tetralogy of fallot	13	
	Great artery transposition	3	
	Arterial trunk	3	
	Interrupted aorta	4	
	Conotruncal anomalies	27	
	Aortic coarctation	3	
	Mitral stenosis	1	
	Aortic coarctation with atrioventricular canal defect	1	
	Aortic coarctation and double outlet right ventricle	2	
	Hypoplastic left heart condition	7	
	Left-sided cardiac lesion	14	
	Atrioventricular canal defect	13	
	Ventricular septal defect	10	
	Atrial septal defect	6	
	Septal defect	28	
	Pulmonary stenosis/tricuspid atresia	5	
	Miscellaneous	6	
	Patent ductus mitral stenosis	2	

DISCUSSION

A few instances of ARSA can be missed by angiography, or the diagnostic criteria for ARSA in the autopsy series can be more lenient than those used in angiography studies. ARSA is caused by a defect in the developing aortic arch. At the point of origin, the aorta protrudes in 60% of the aberrant left subclavian arteries. Although right radial access has not been reported to be compromised, this can be aneurysmal and necessitate surgery in exceedingly rare cases. The esophagus and the windpipe are the most common routes of transmission for ARSA, however, the bacteria can also move anterior to the trachea [13]. The series' low prevalence shows that many ARSA patients are missed with CAG screening. Alternatively, it's conceivable that some patients with ARSA The majority of aortic arch abnormalities are ARSA. Chest X-ray whom we were unable to identify had previously attempted right results and esophagography images are used together to diagnose radial access but were unsuccessful. Since insufficient access to the and differentiate arch abnormalities. Although the performance subclavian artery is far more prevalent than insufficient access to of these various imaging modalities has not been assessed, echothe ascending aorta, we think this is very improbable [14]. This cardiography, CT, and MR angiography can all be used to ilseries provides further evidence that CAG performed through lustrate the vascular architecture and its connection to the surthe right radial access is feasible for some individuals with ARSA. rounding structures. Angiography can be necessary in some cases. The use of ARSA has been linked to longer procedures, more ra- Minimally invasive surgery and endovascular procedures are safe diation exposure, larger volumes of contrast, and more catheters approaches to treating a symptomatic ARSA, however, the symp-[15]. The ARSA cases had almost double the metrics of our regu- toms can persist even after the repair. An aneurysmal lusorian arlar right radial access patients throughout this time, as shown by tery should be treated aggressively, despite the high risk of death the research. Access to the ascending aorta is complicated when from the large surgical mortality associated with the elective protreating a patient with AL by a right radial approach because the cedure, since this illness ruptures quickly and kills quickly. More aberrant subclavian artery can be angled at an extreme N 45° with study is needed to corroborate reports that endovascular exclusion the aortic arch. In addition, it can be difficult for patients with AL can reduce AL aneurysm growth and symptoms in those who are to find suitable support during PCI performed by the right radial not good surgical candidates. Since access to the main aorta or approach. The right radial artery is typically used during trans- coronary arteries is challenging, aortography-based diagnosis for radial CAGs; Still, the left radial artery can offer heart access with AL can be needed to perform subsequent procedures through the fewer catheters, time, and radiation [16]. Left radial access has a left radial artery. Analyzing previous chest CT or MRI examinashorter learning curve than femoral access because catheters enter tions and thinking about alternatives to right radial access during coronary arteries via the same vascular path. Patients with ARSA pre-procedural planning is a good idea when AL is prevalent. can benefit more from left radial access because the path from the

radial artery to the ascending aorta is more direct. Angiographers' experience can alter the consensus that ARSA presents an anatomical obstacle. Even the most optimistic radial operator needs to keep in mind that if gaining radial access proves challenging, the operator will need to weigh the benefits of sticking with the initial method against the costs of exploring alternate entry points. Keeping a catheter manipulated for too long can increase the risk of a stroke [17]. Consequently, it is conjectured that in the great majority of ARSA patients, right radial access works well when performed without the surgeon being aware of anatomic variance.

CONCLUSION

REFERENCES	1.	Tian D, Meng J. Exercise for prevention and relief of cardiovascular disease: prognoses, mechanisms, and approaches. Oxid Med Cell Longev. 2019;2019:1-9.	11.	Fernández-Alvarez V, Suárez C, de Bree R, Management of extracranial arteriovenous malformations of the head and neck. Auris Nasus Larynx. 2020;47:181-190.
REI	2.	Groenewegen A, Rutten FH, Mosterd A, Hoes AW. Epidemiology of heart	12.	Dogan NU, Dogan S, Favero G, Köhler C, Dursun P. The basics of senti-
Ш	_	failure. Eur J Heart Fail. 2020;22:1342-1356.		nel lymph node biopsy: anatomical and pathophysiological considerations
R	3.	Gibbins IL, Morris JL, Furness J, Costa M. Innervation of systemic blood		and clinical aspects. J Oncol. 2019;2019:1-8.
		vessels. In: Nonadrenergic Innervation of Blood Vessels. Boca Raton: CRC Press; 2019.1-36.	13.	Inam H, Sohail AA, Asif N, Ahmad W. Aberrant right subclavian artery with an atrial septal defect: simultaneous repair via median sternotomy. Inter-
	4.	Al Badarin FJ, Malhotra S. Diagnosis and prognosis of coronary artery		act Cardiovasc Thorac Surg. 2020;67:30-33.
	4.	disease with SPECT and PET. Curr Cardiol Rep. 2019;21:1-8.	14.	Riangwiwat T, Limpruttidham N, Mumtaz T, Blankenship JC. Coronary an-
	5.	Umar A, Atabo S. A review of imaging techniques in scientific research/		giography in patients with arteria lusoria via right radial access: a case
		clinical diagnosis. MOJ Anat Physiol. 2019;6:175-183.		series and literature review. Cardiovasc Revasc Med. 2020;21:417-421.
	6.	Ratnam R, Quayle M, Crock J, Lazarus M, Fogg Q, et al. Challenges in	15.	Jansen M, Khandige A, Kobeiter H, Vonken EJ, Hazenberg C, et al. Three-
		creating dissectible anatomical 3D prints for surgical teaching. J Anat.		dimensional visualization of endovascular guidewires and catheters based
	_	2019;234:419-437.		on laser light instead of fluoroscopy with fiber optic real shape technology:
	7.	Jegatheeswaran A, Devlin PJ, McCrindle BW, Features associated with		preclinical results. Eur J Vasc Endovasc Surg. 2020;60:135-143.
		myocardial ischemia in the anomalous aortic origin of a coronary artery: a Congenital Heart Surgeons' Society study. J Thorac Cardiovasc Surg.	16.	Aminian A, Sgueglia GA, Wiemer M. Distal versus conventional radial ac- cess for coronary angiography and intervention: Design and rationale of
		2019;158:822-834.		DISCO RADIAL study. Am Heart J. 2022;244:19-30.
	8.	Bussani R, Castrichini M, Restivo L. Cardiac tumors: diagnosis, prognosis,	17.	Cha JG, Hong J. Concurrent pulmonary arteriovenous malformation and
		and treatment. Curr Cardiol Rep. 2020;22:1-3.		pulmonary embolism causing stroke: a therapeutic dilemma. CVIR Endo-
	9.	Schicchi N, Fogante M, Esposto Pirani P. Third-generation dual-source		vasc. 2022;5:4.
		dual-energy CT in pediatric congenital heart disease patients: state-of-the-		
		art. Radiol Med. 2019;124:1238-1252.		
	10.	Soubeyrand M, Melhem R, Protais M, Artuso M, Crézé M. Anatomy of the		
		median nerve and its clinical applications. Hand Surg Rehabil. 2020;39:2-18		